

KALKA DENTAL COLLEGE

DEPARTMENT OF CONSERVATIVE AND ENDODONTICS
CLINICAL CASES

CASE 1

- ▶ RADIX ENTOMOLARIS WRT 36
- ▶ Operator : DR PANNA MANGAT
- ▶ Observer : DR BHARATH
DR AABHANSH
DR MANDEEP
DR KARTIKA



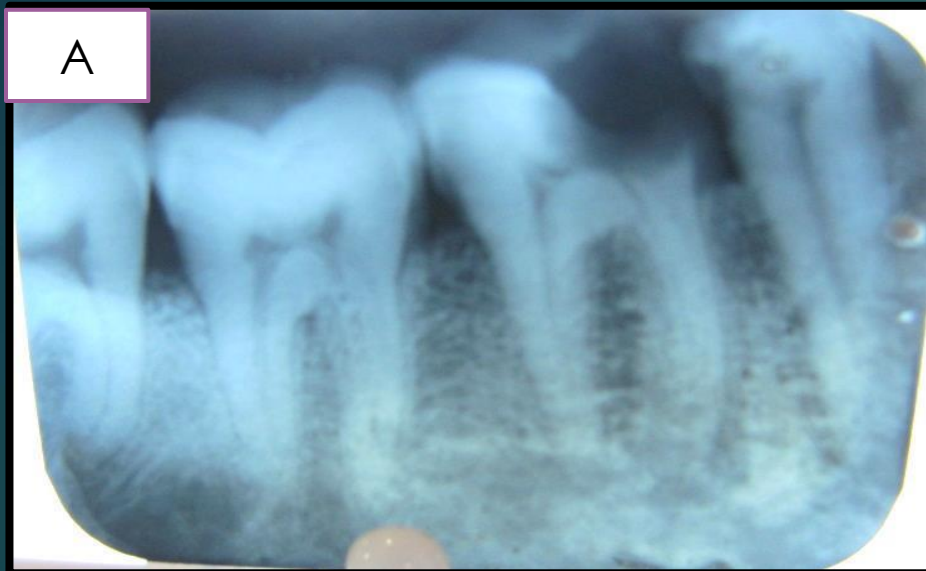

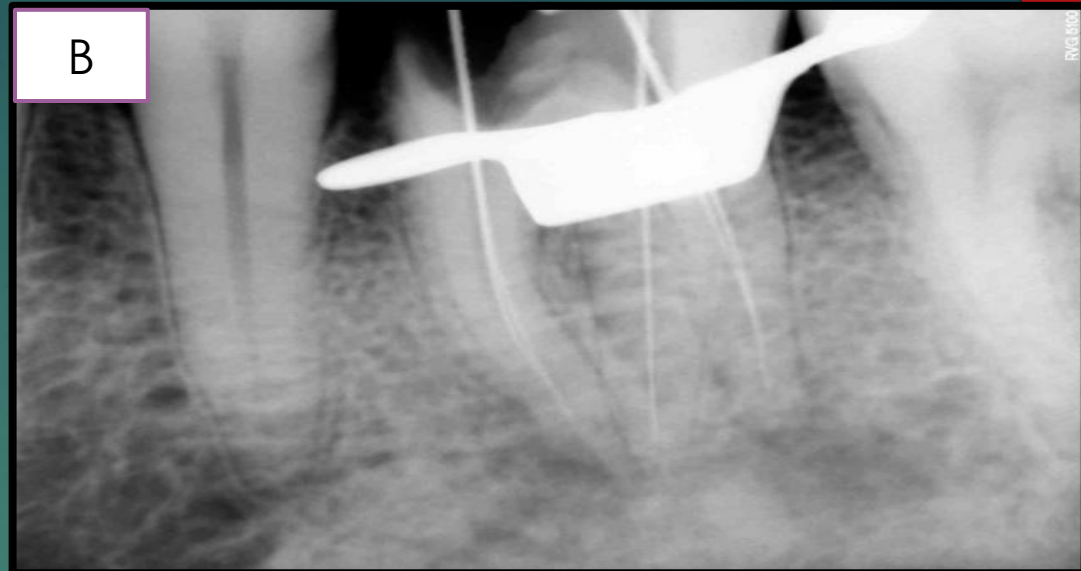

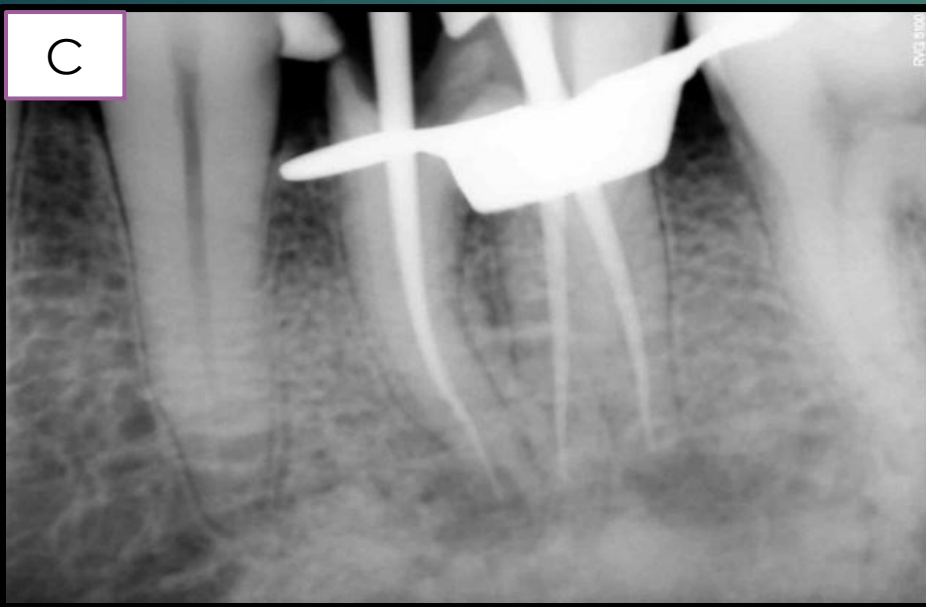

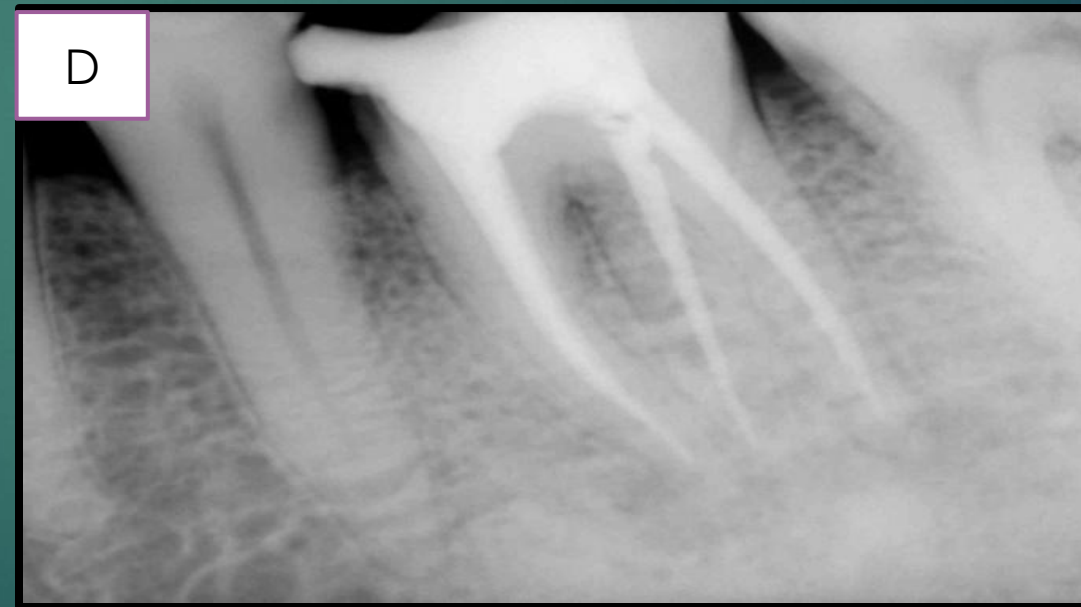

A) PRE OPERATIVE RADIOGRAPH B) WORKING LENGTH C) MASTER CONE D) OBTURATION AND POST ENDO RESTORATION

CASE 2

- ▶ EXTRA CANALS WRT 35
- ▶ OPERATOR : DR GAURAVI BAJPAI
- ▶ OBSERVER : DR BHARATH
DR MANDEEP
DR AABHANSH
DR KARTIKA



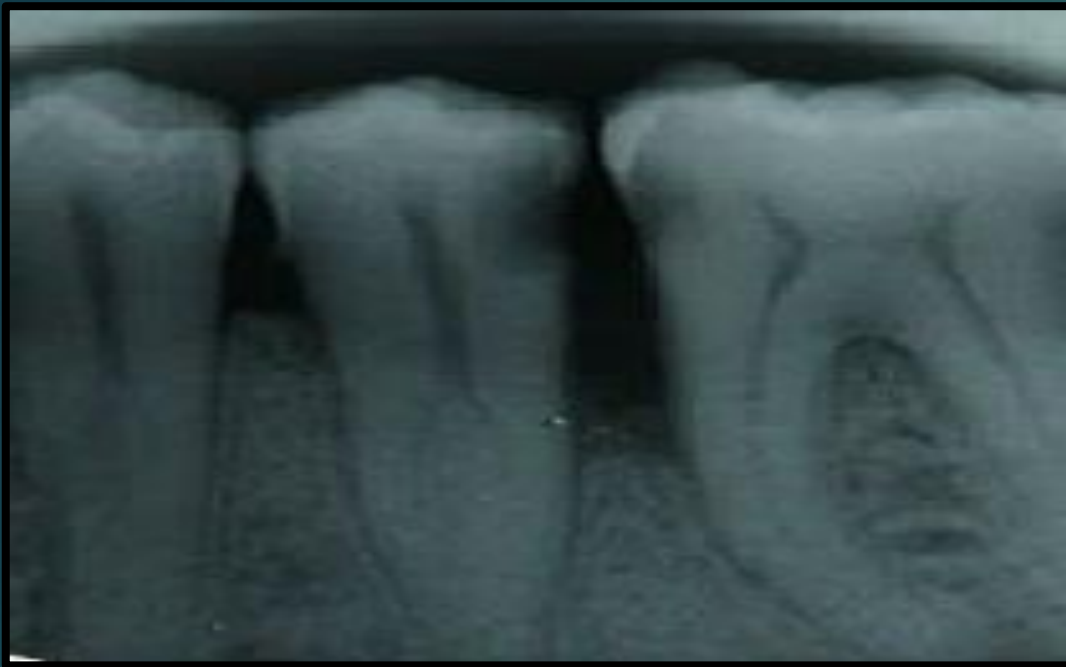

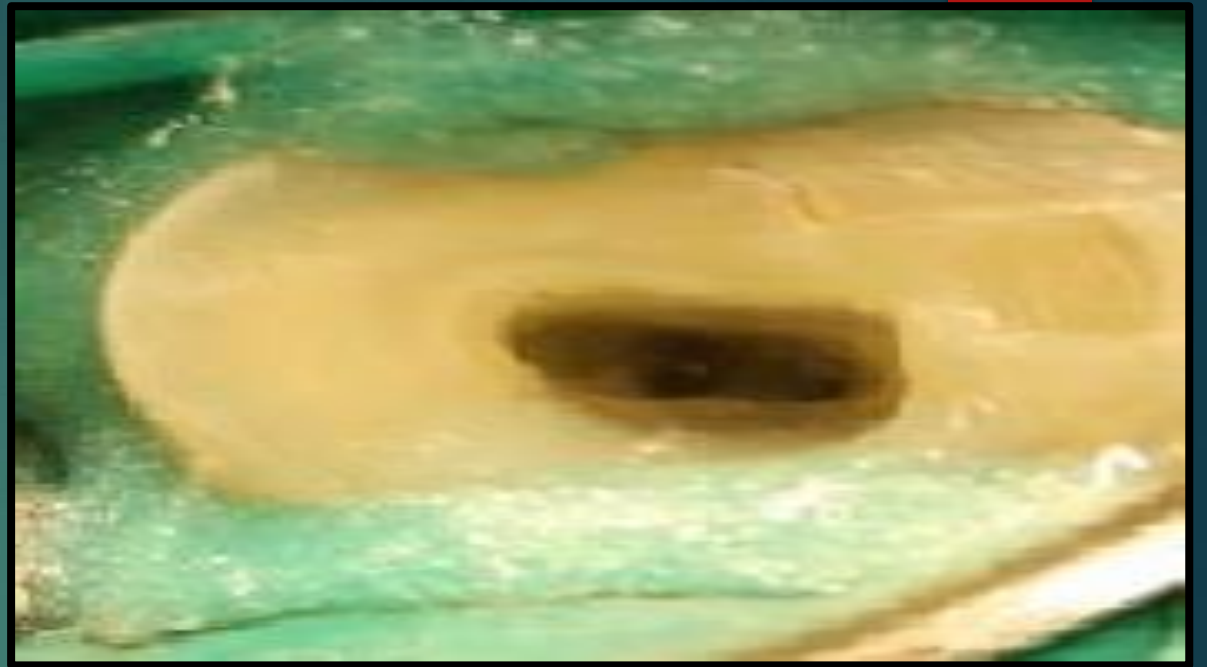

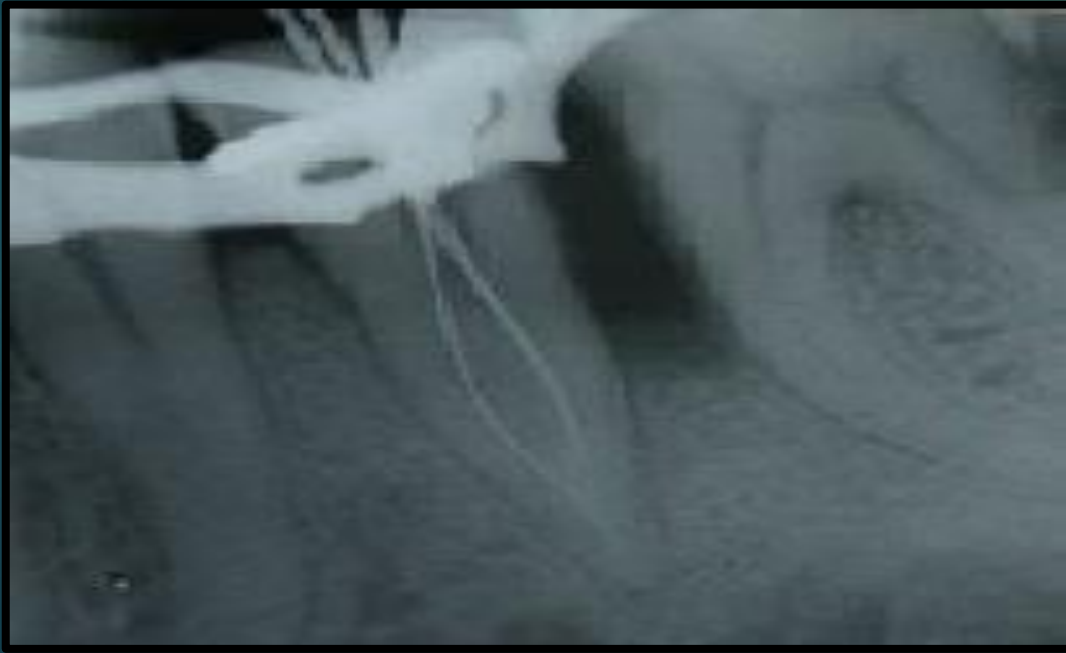

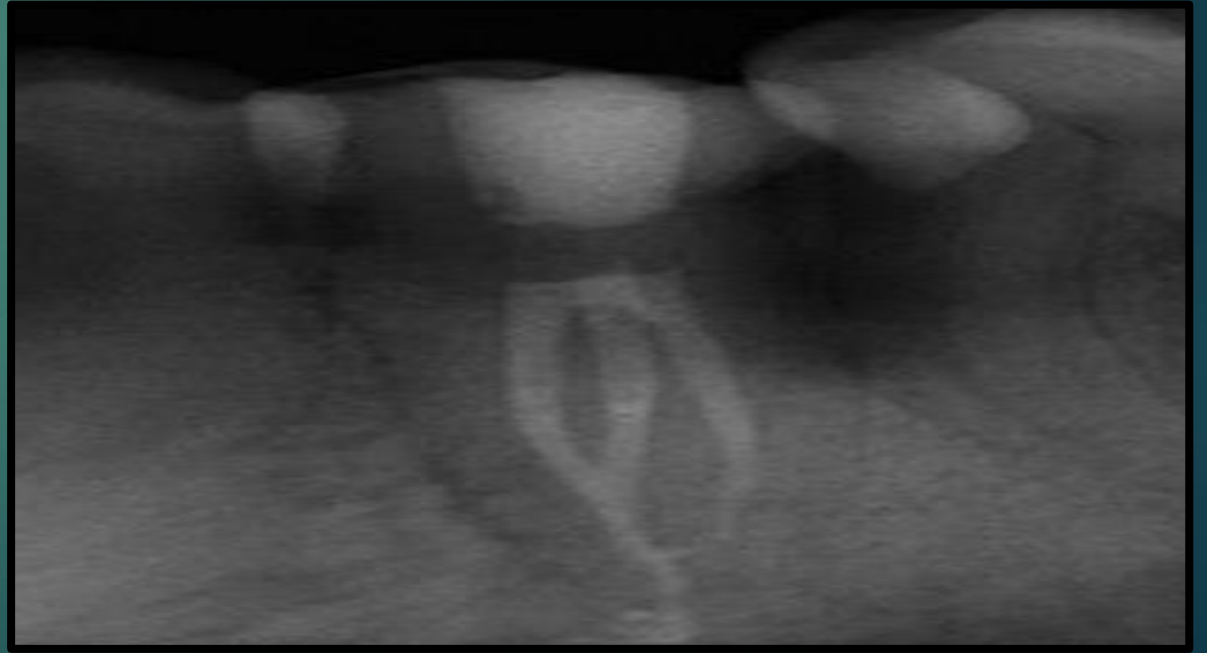

CASE 3

- ▶ FILE RETRIEVAL WRT 35
- ▶ OPERATOR : DR GAJENDRA SINGH
- ▶ OBSERVER : DR BHARATH
DR AABHANSH
DR MANDEEP
DR KARTIKA



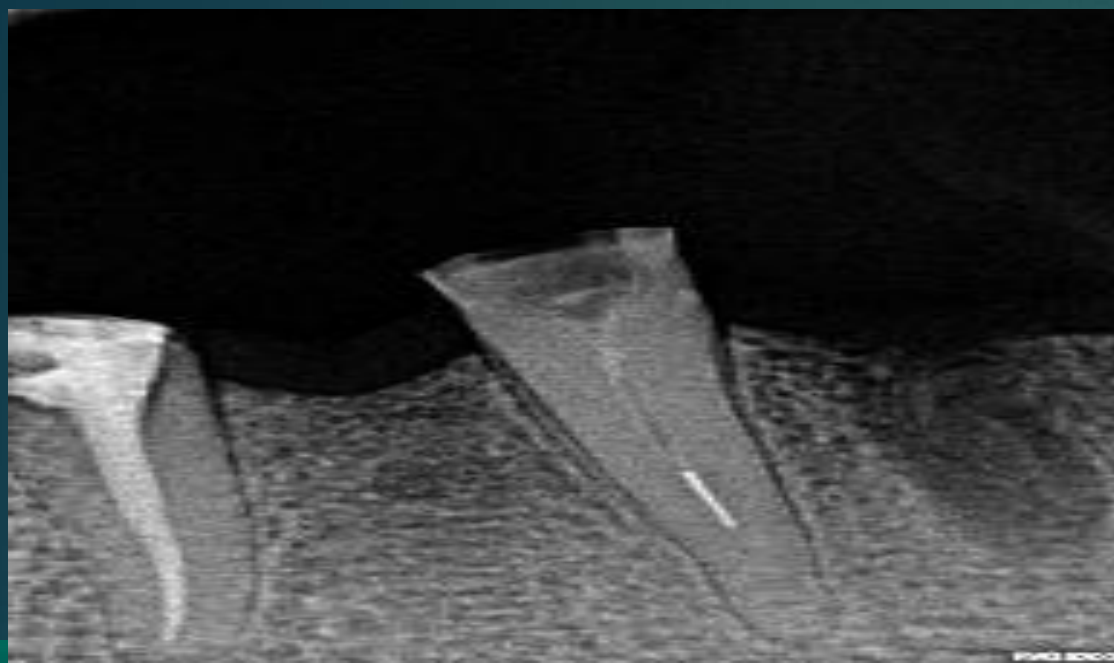

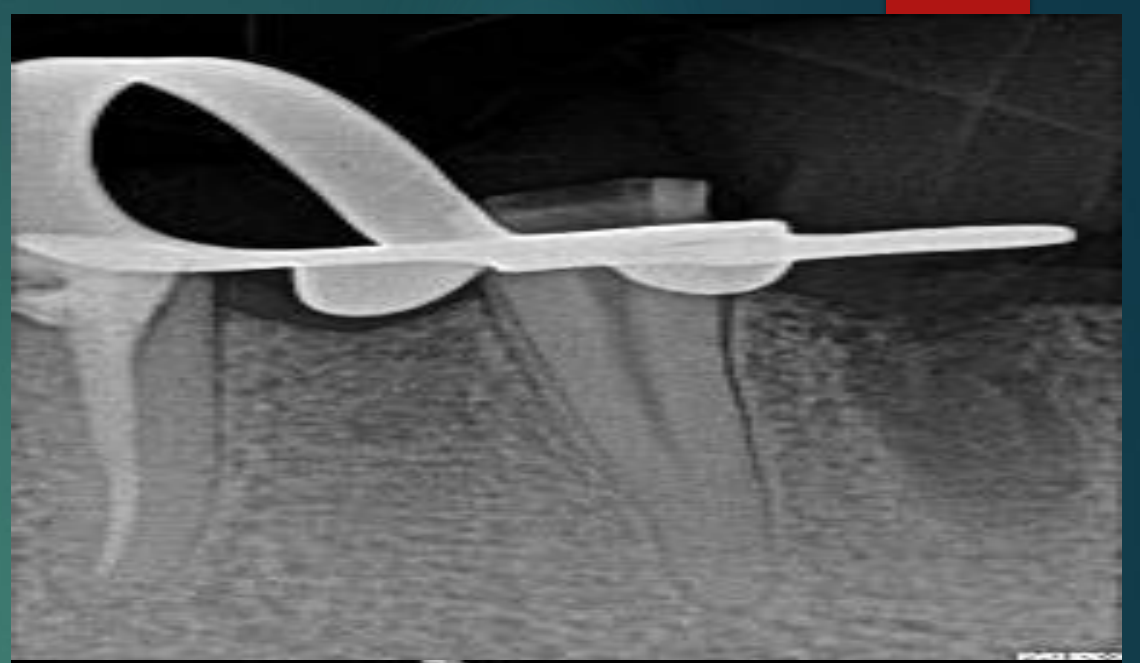

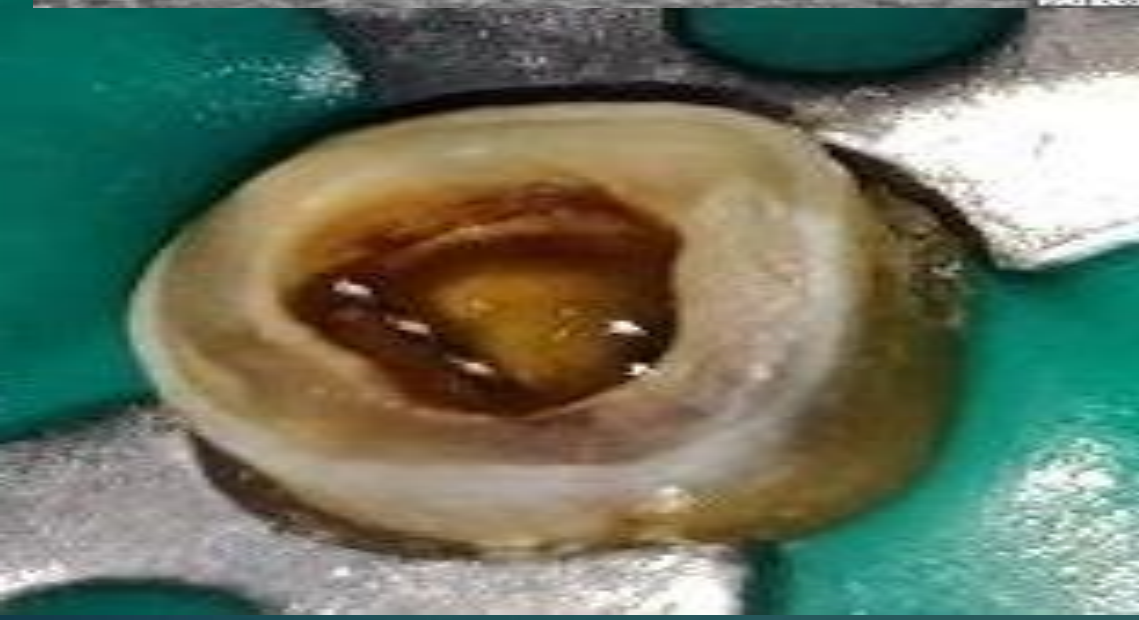

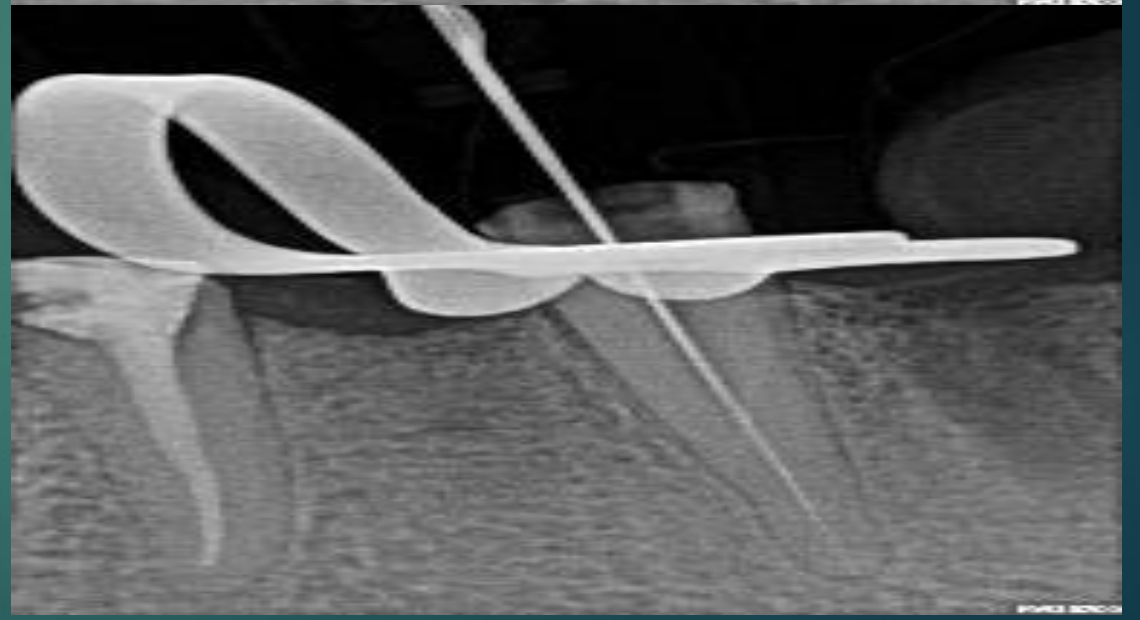

CASE 4

- ▶ RADIX ENTOMOLARIS WRT 46
- ▶ OPERATOR : DR VISHWANATH
- ▶ OBSERVER : DR BHARATH
DR MANDEEP
DR KARTIKA
DR AABAHANSH



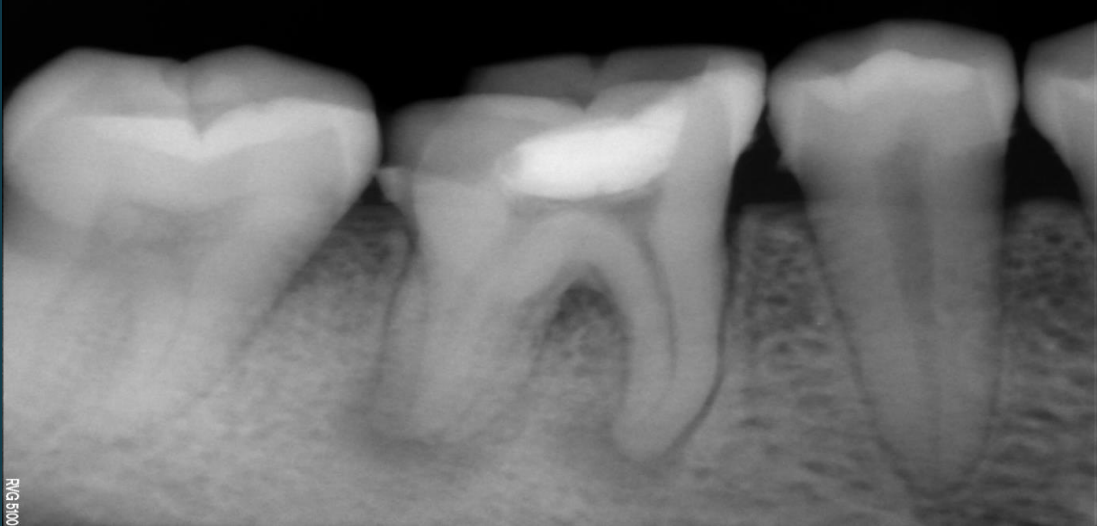

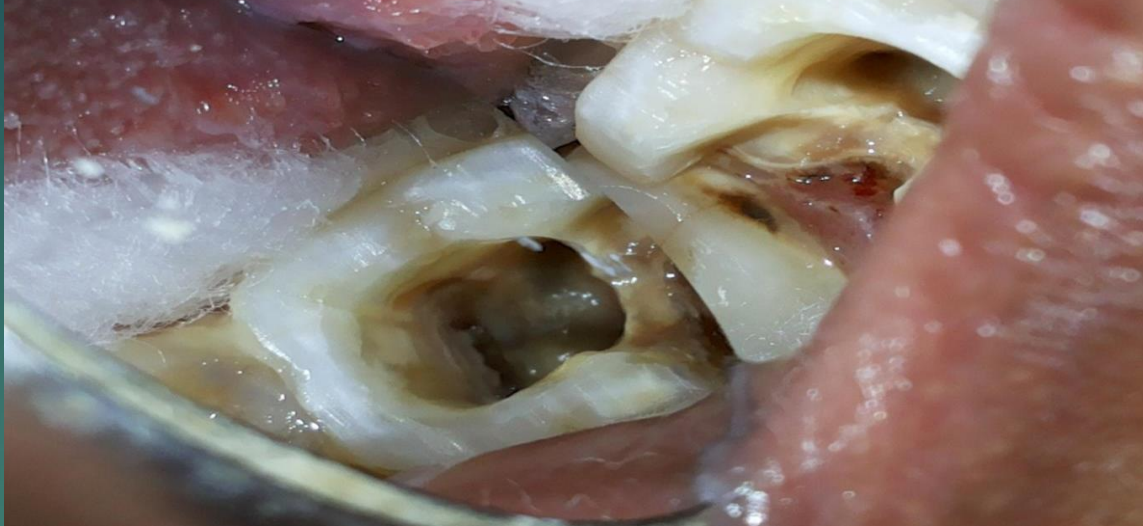

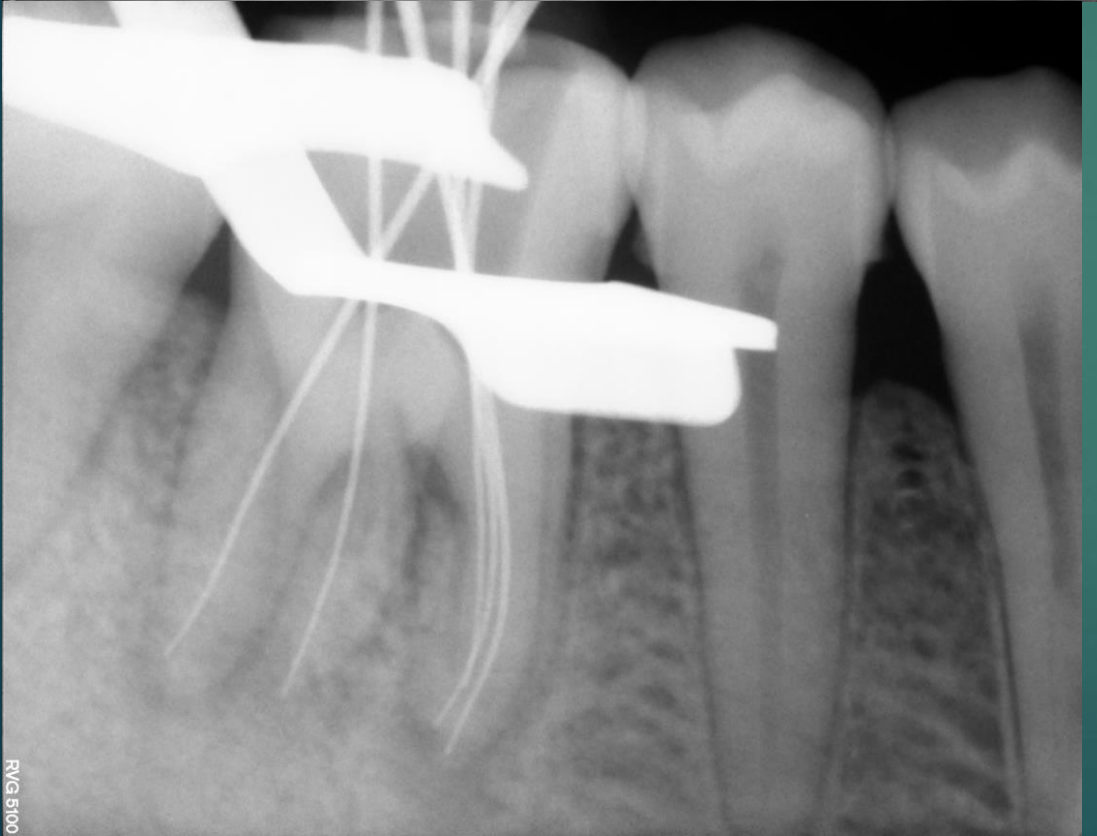

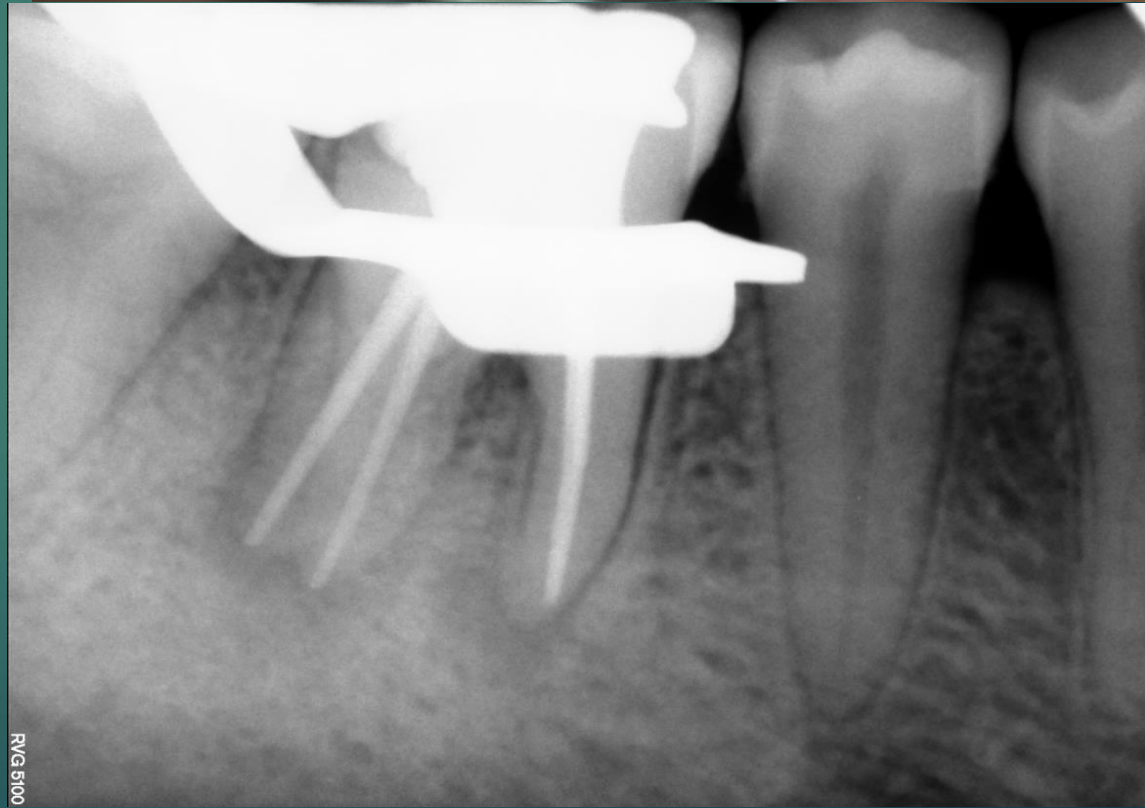

CASE 5

- ▶ COMPOSITE ANGLE BUILD UP WRT 11
- ▶ OPERATOR : DR KARTIKA
- ▶ OBSERVER : DR MANDEEP
DR AABHAANSH



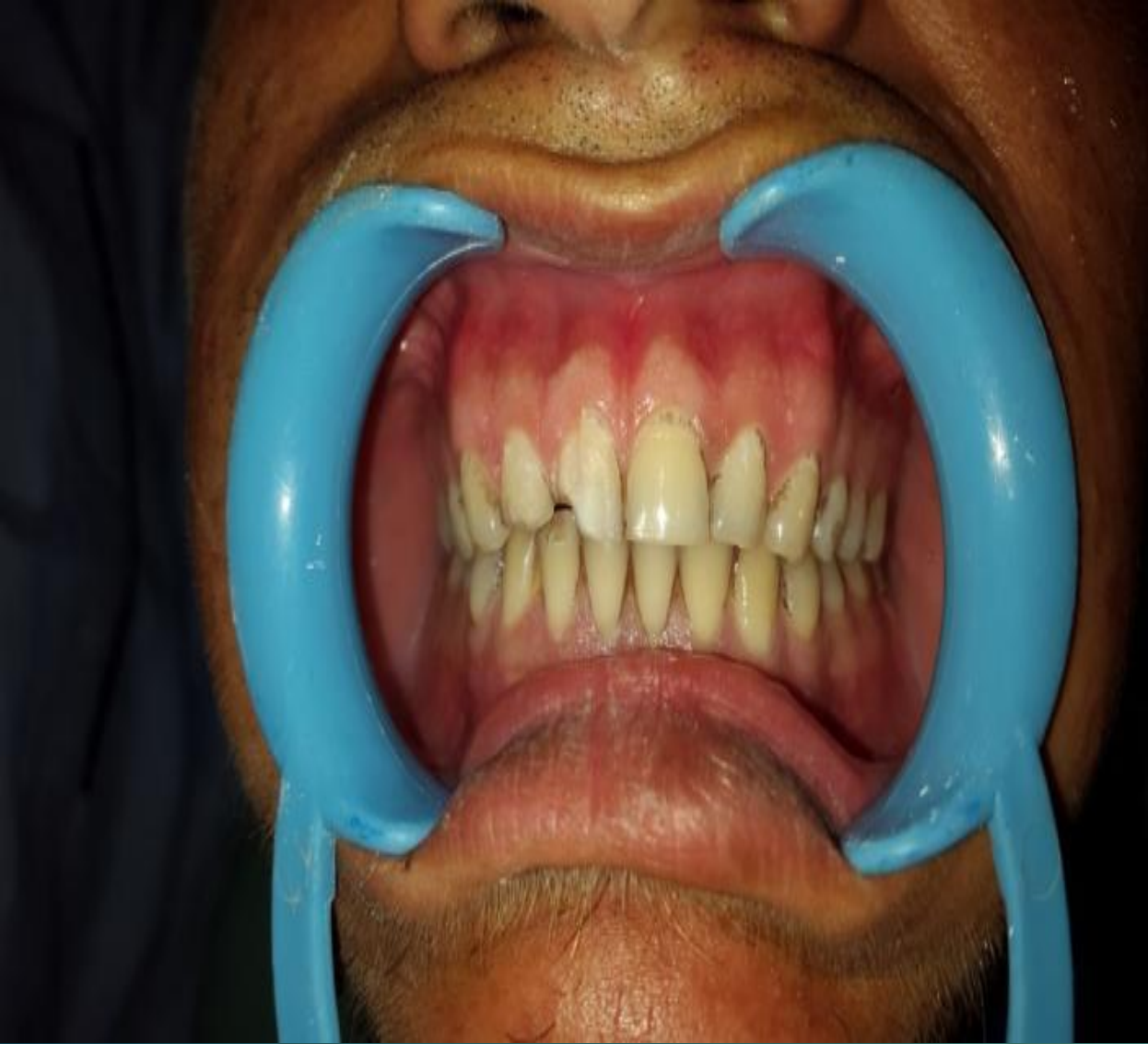

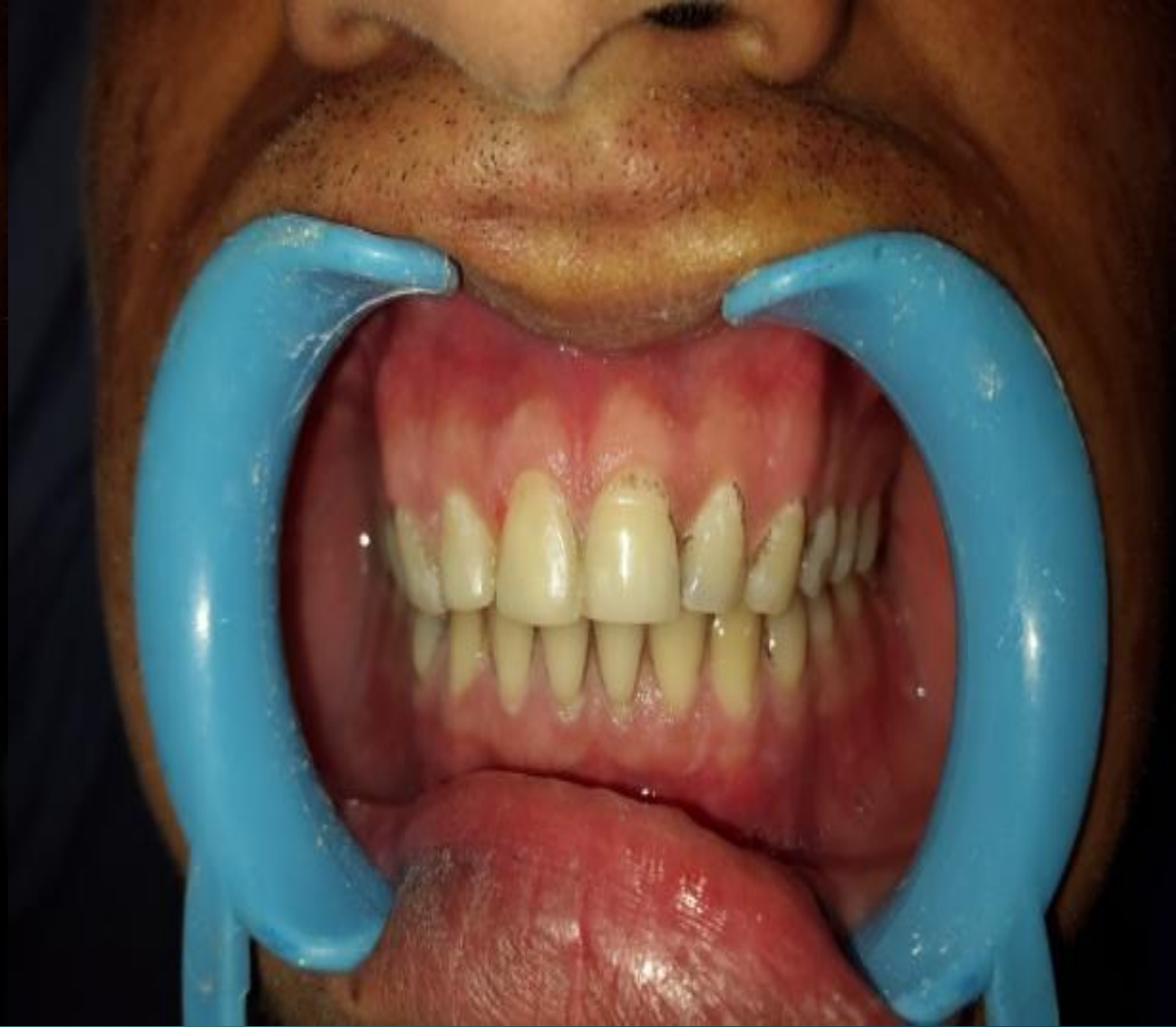

CASE 6

- ▶ MIDLINE DIASTEMA CLOSURE WRT 11 ,21
- ▶ OPERATOR : DR MANDEEP
- ▶ OBSERVER : DR AABHANSH
DR KARTIKA



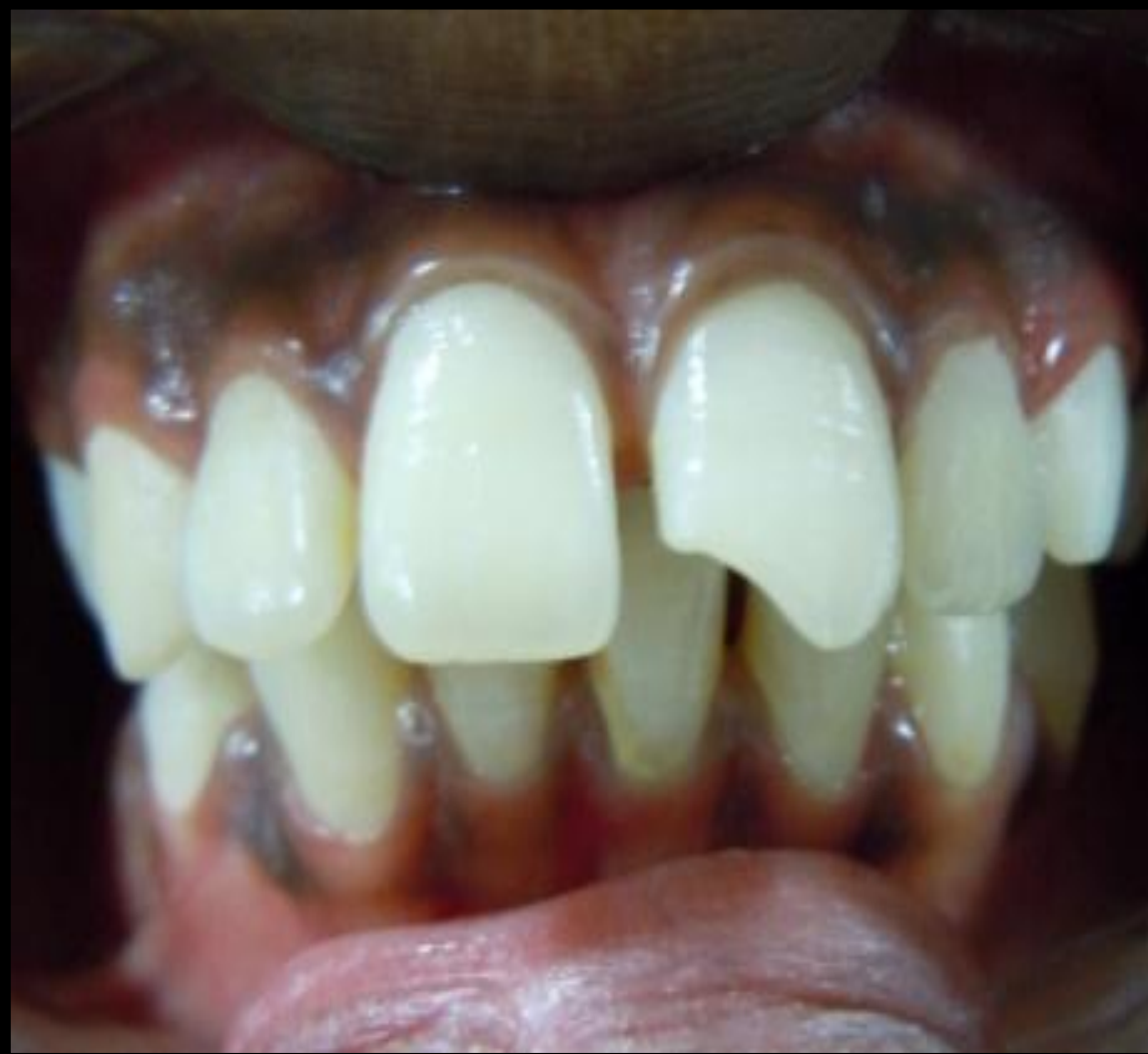

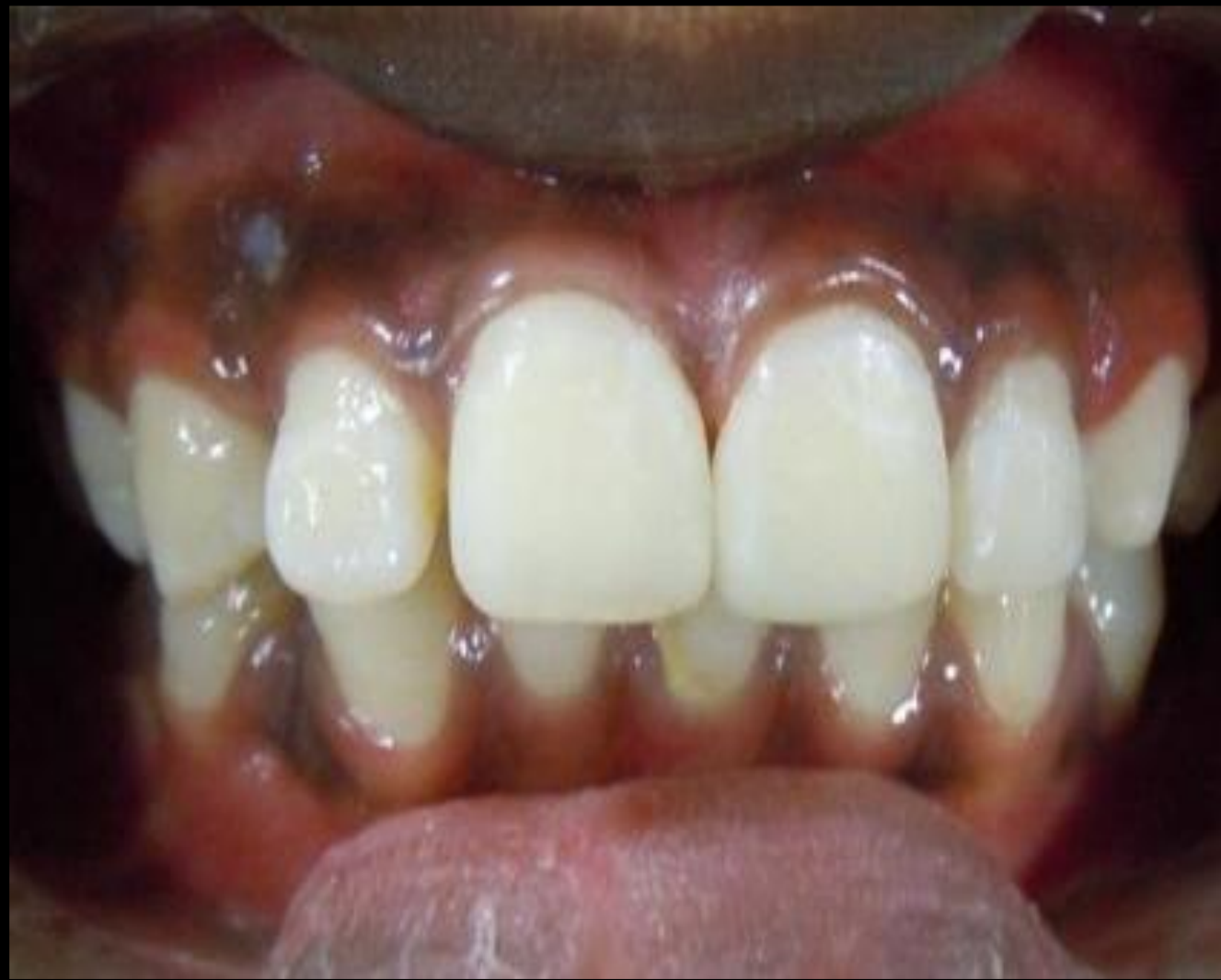

CASE 7

- ▶ DIRECT COMPOSITE VEENERS
- ▶ OPERATOR : DR BHARATH
- ▶ OBSERVER : DR KARTIKA
DR AABHANSH
DR MANDEEP



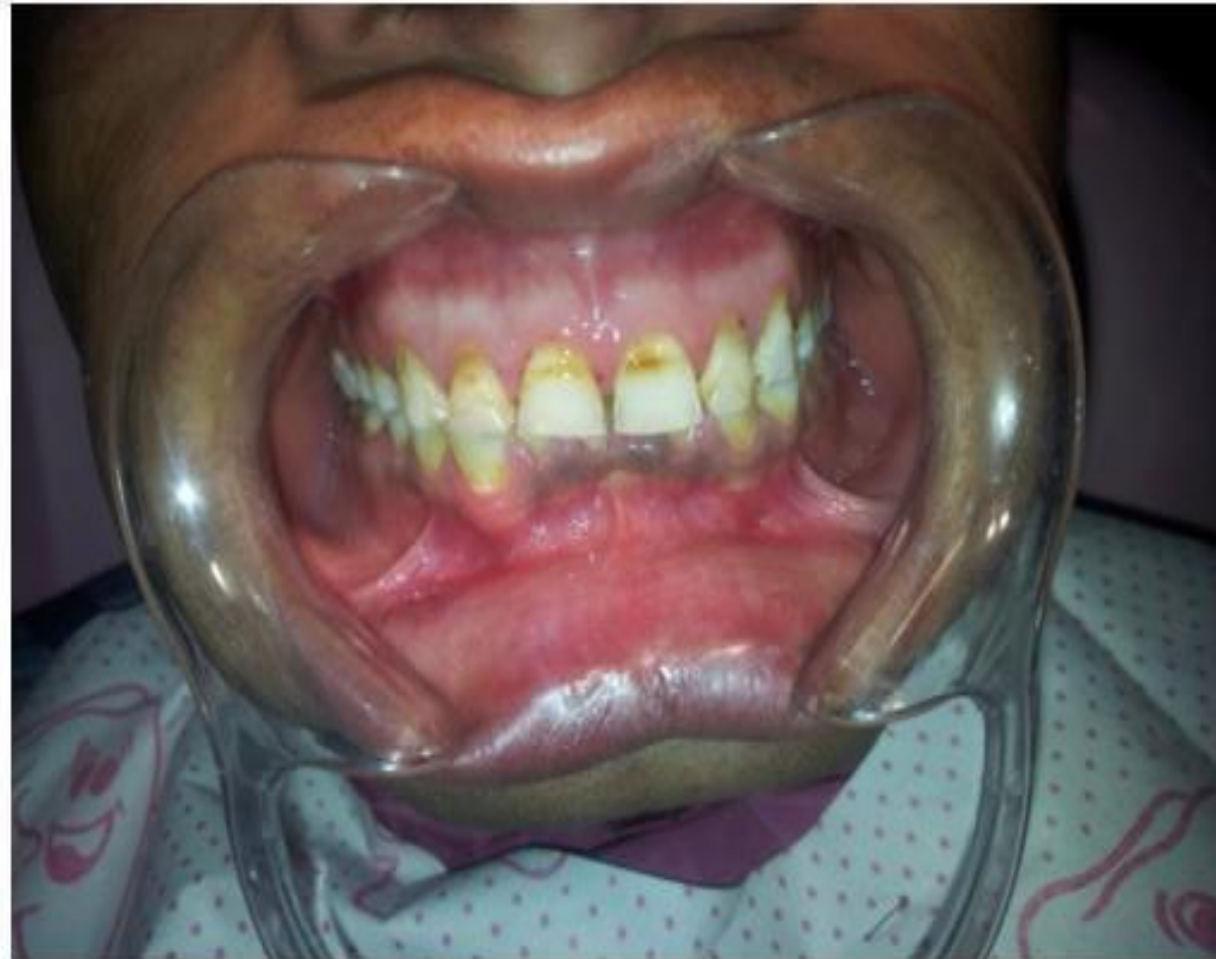

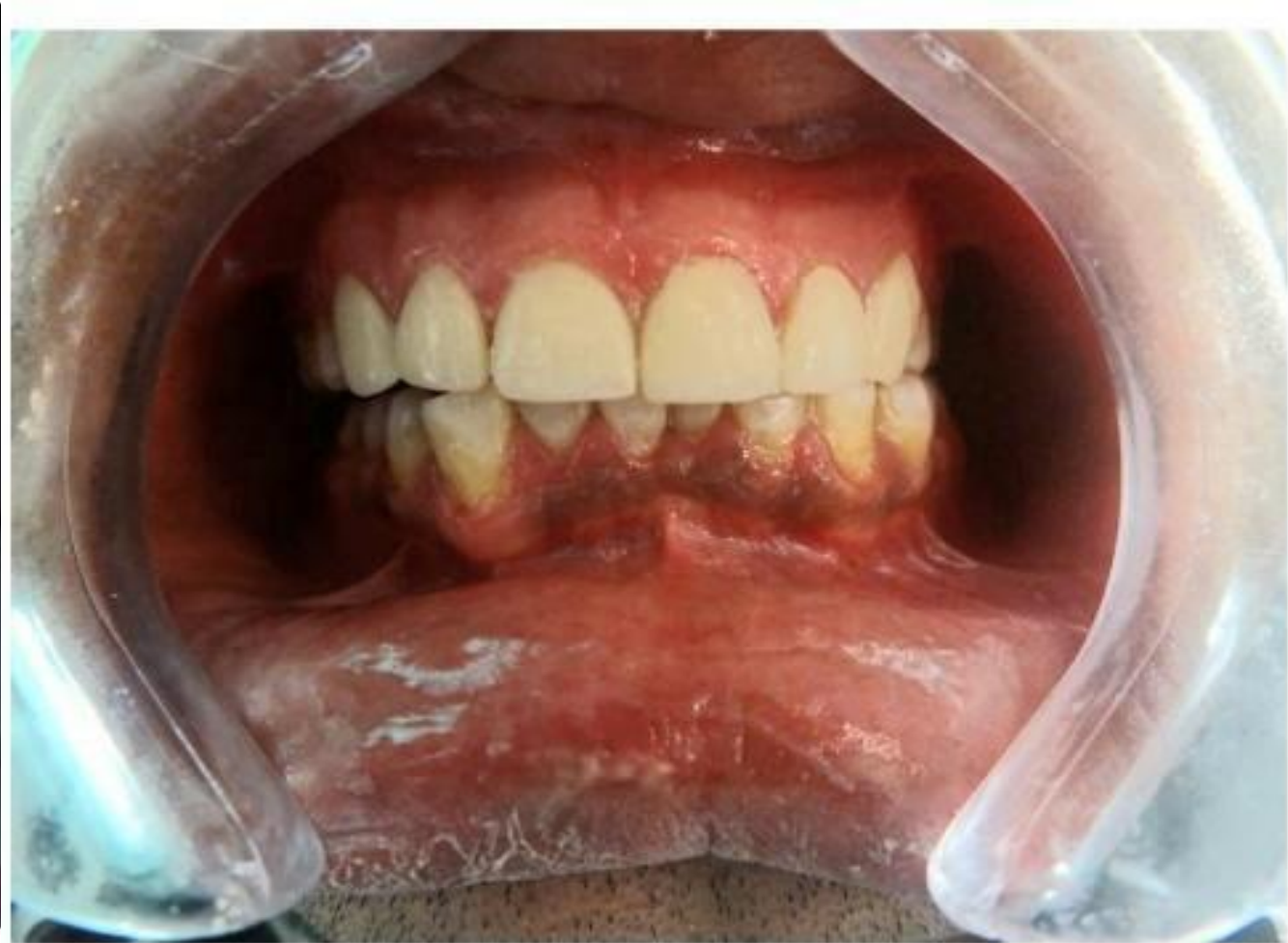

CASE 8

- ▶ CUSTOM POST WRT 21
- ▶ OPERATOR : DR AABHANSH
- ▶ OBSERVER : DR MANDEEP
DR KARTIKA
DR BHARATH



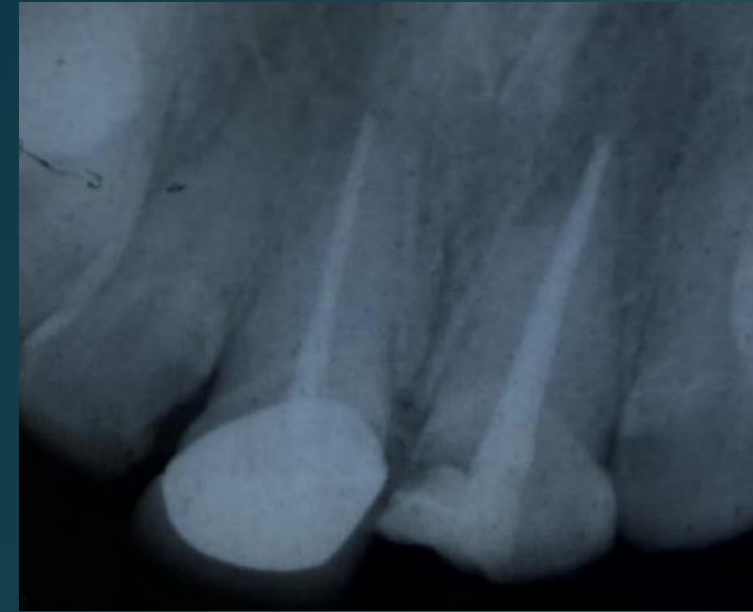

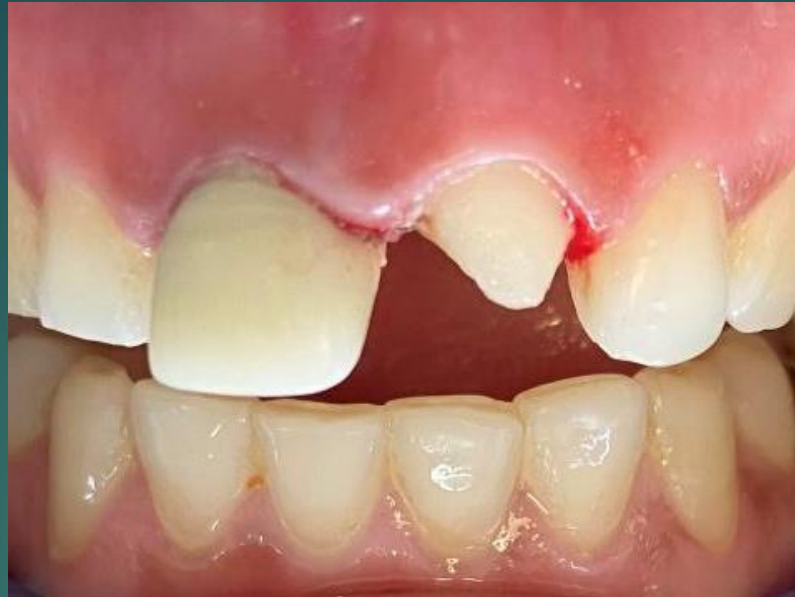

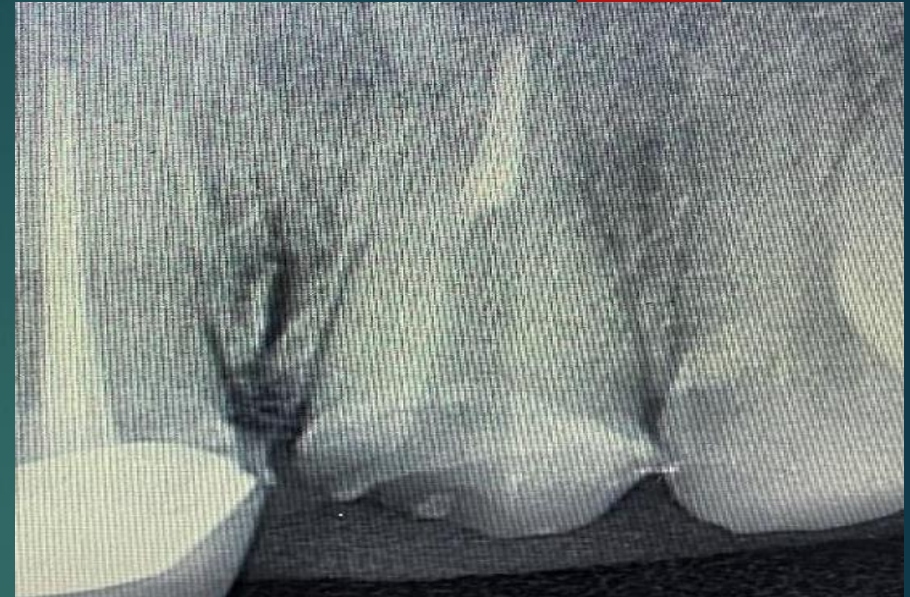

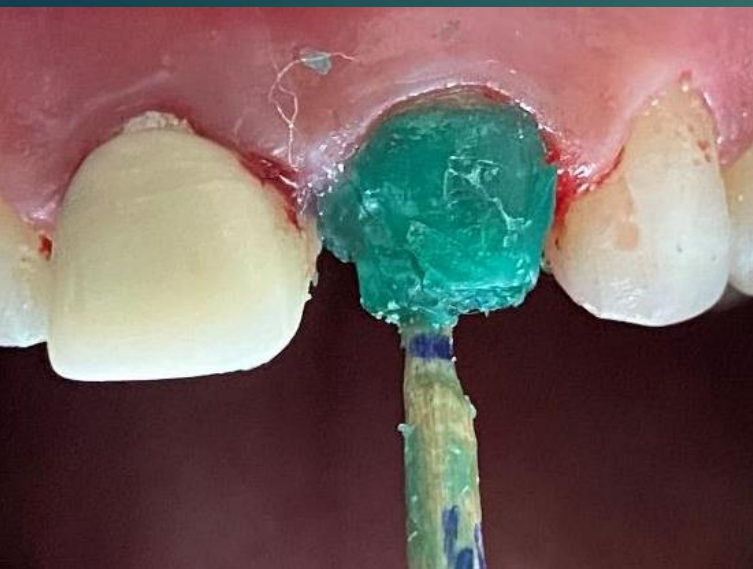

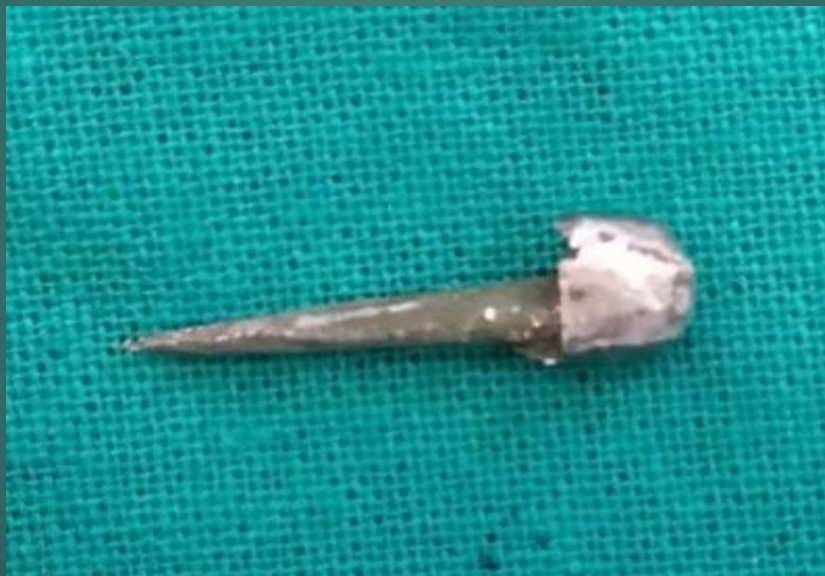

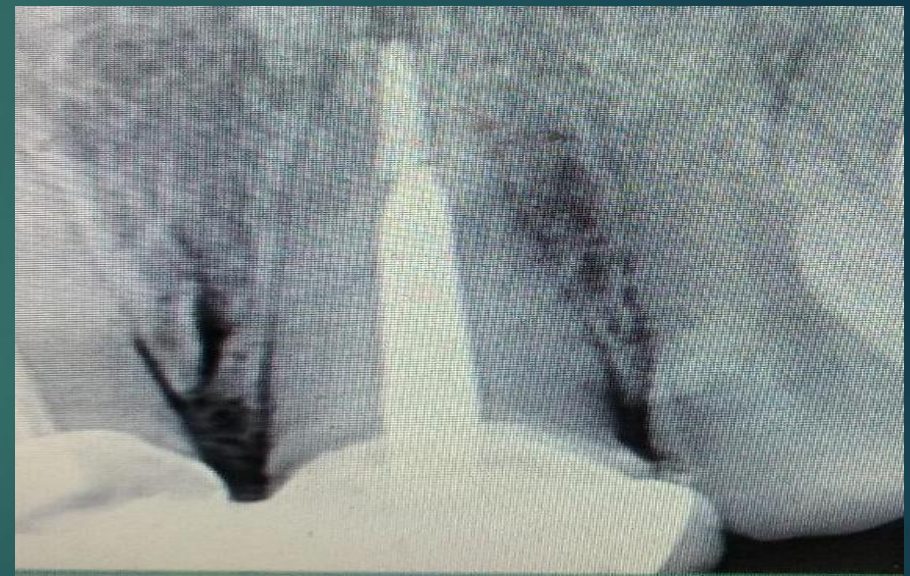

CASE 9

- ▶ APICOECTOMY WRT 21
- ▶ OPERATOR : DR PANNA MANGAT
- ▶ OBSERVER : DR MANDEEP
DR KARTIKA
DR AABAHANSH
DR BHARATH



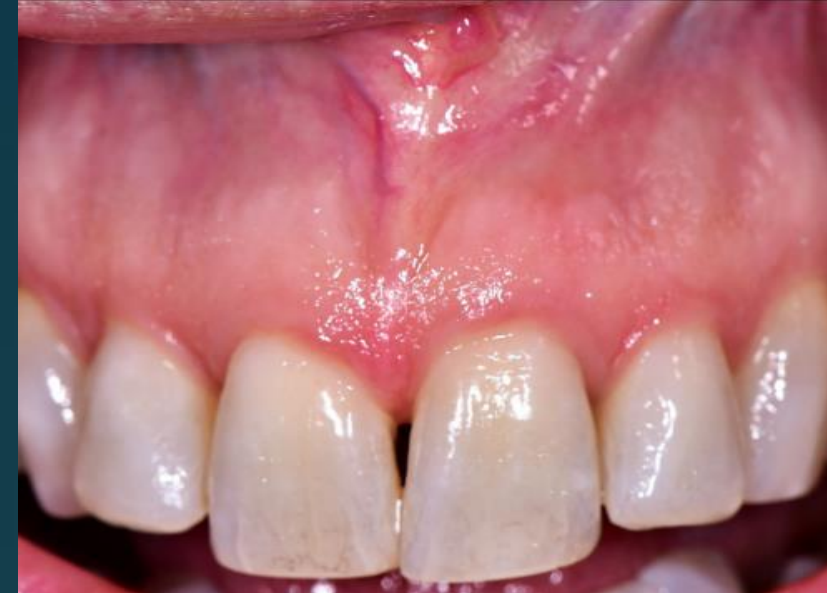

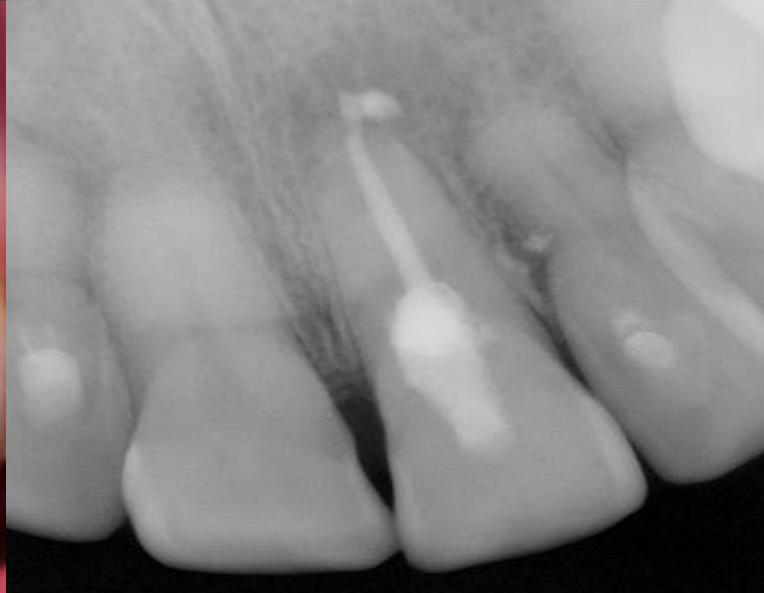

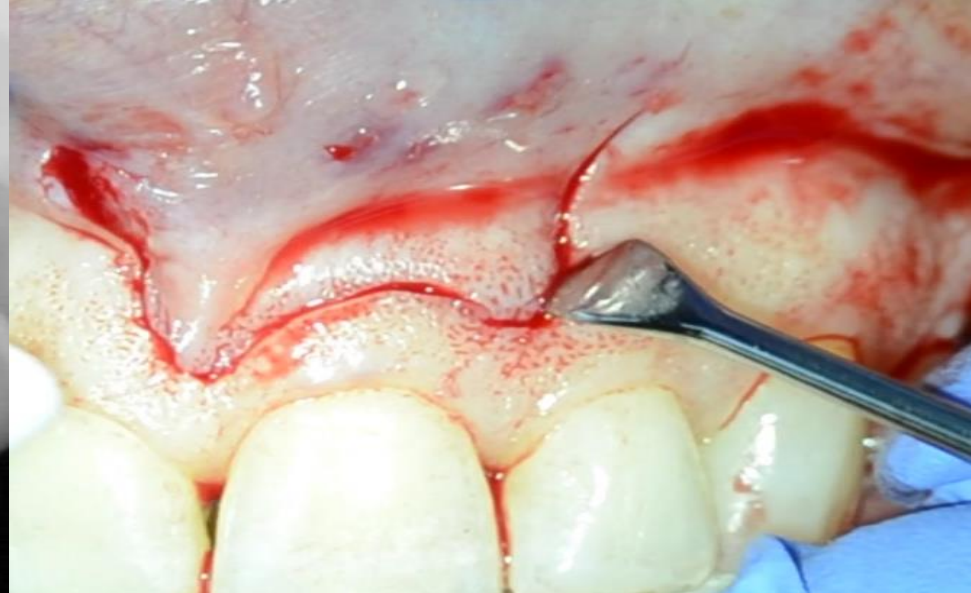

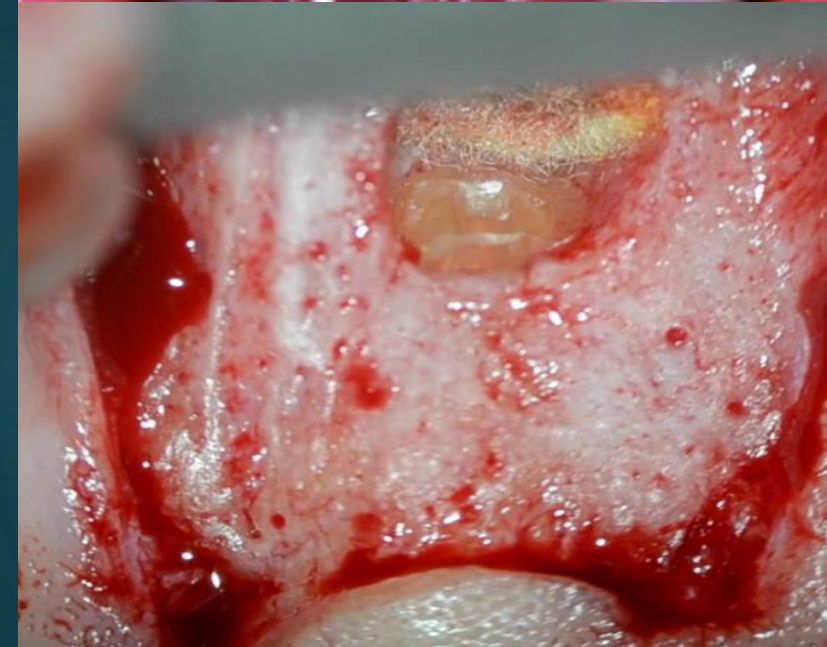

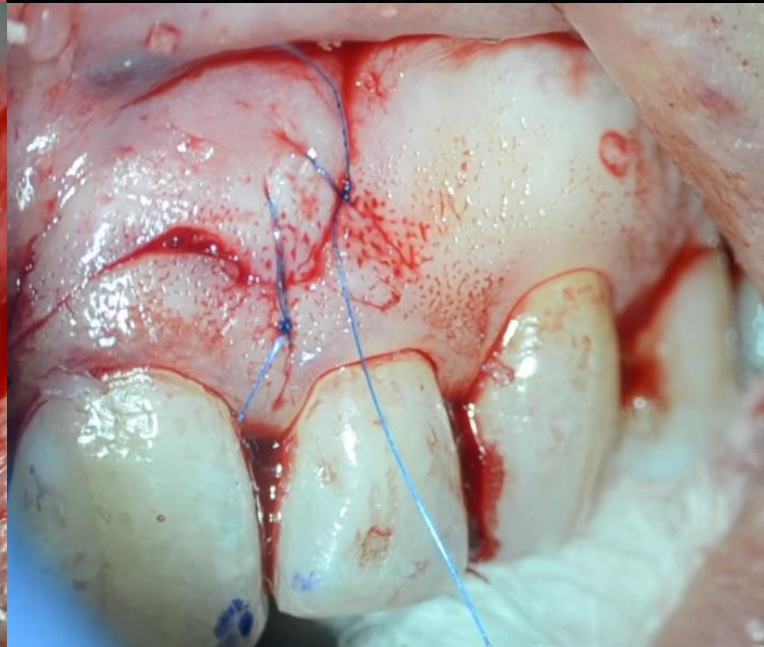

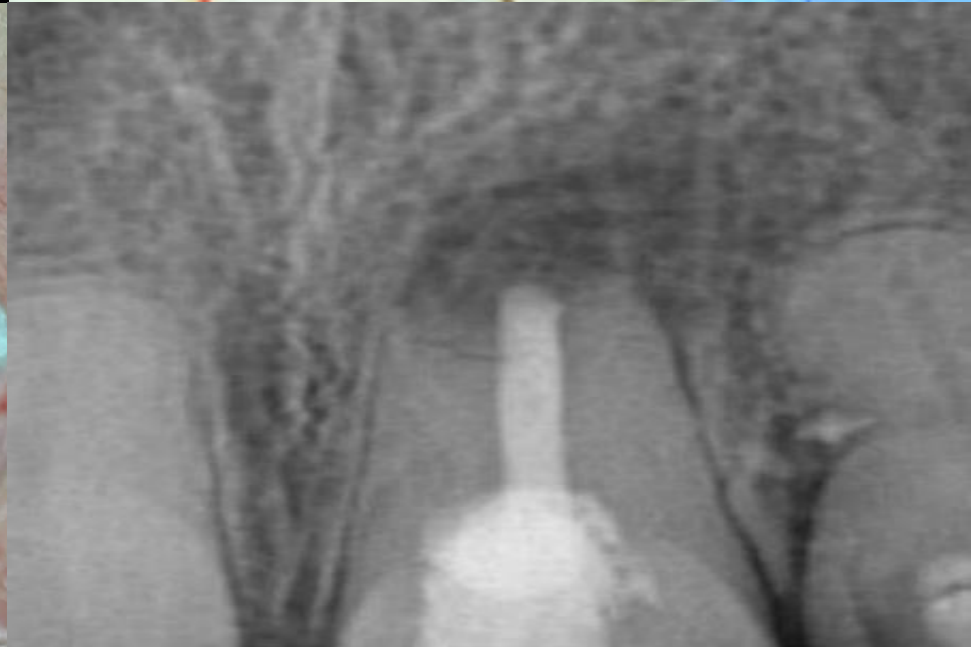

CASE 10

- ▶ INSTRUMENT RETRIEVAL WRT 46
- ▶ OPERATOR : DR GAURAVI BAJPAI
- ▶ OBSERVER : DR BHARATH
DR AABAHANSH
DR DR MANDEEP
DR KARTIKA



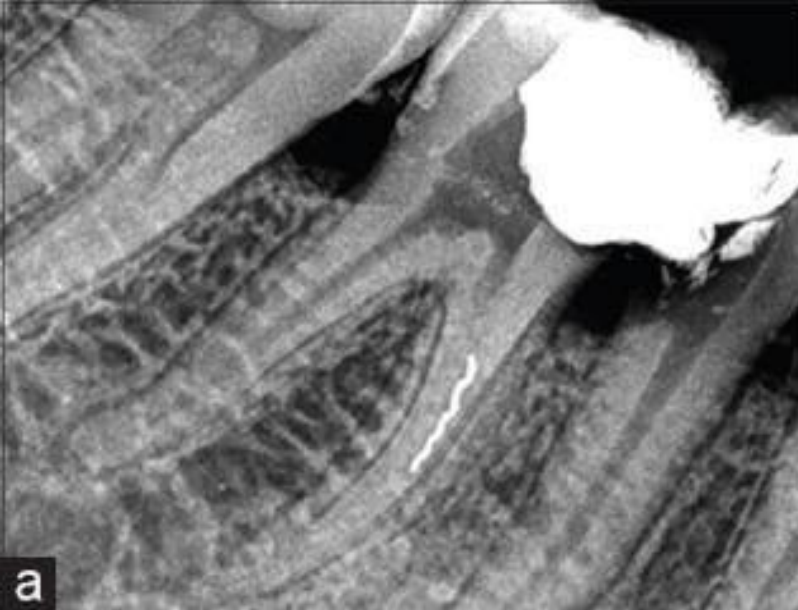

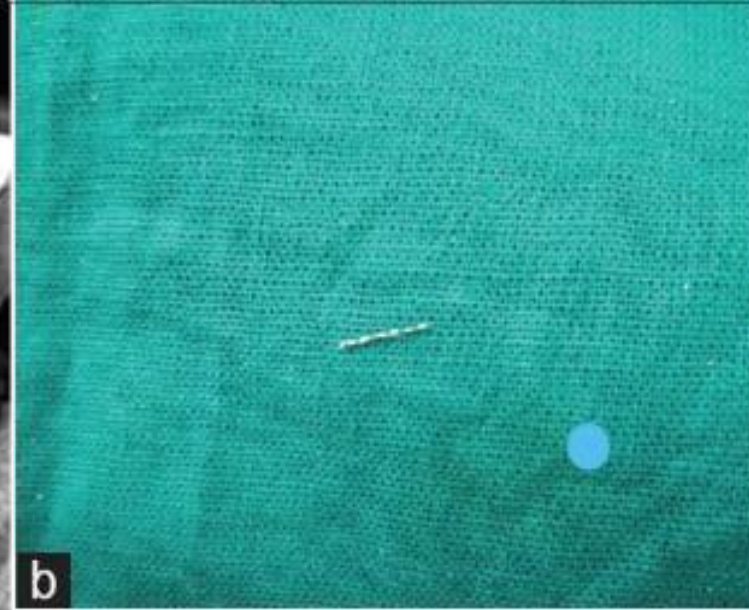

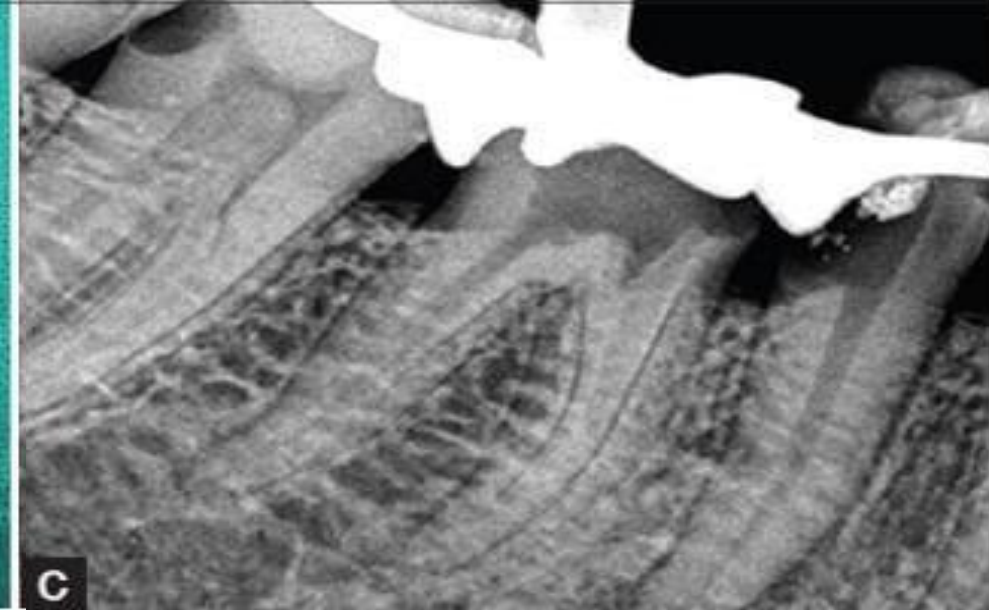

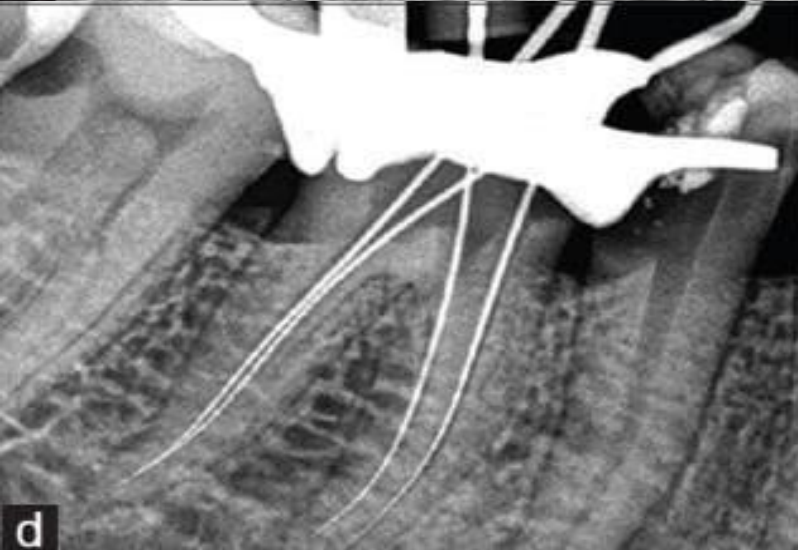

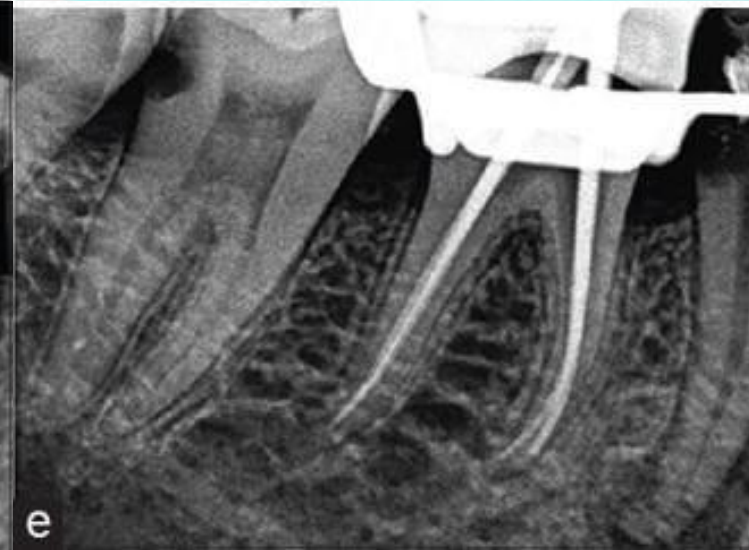

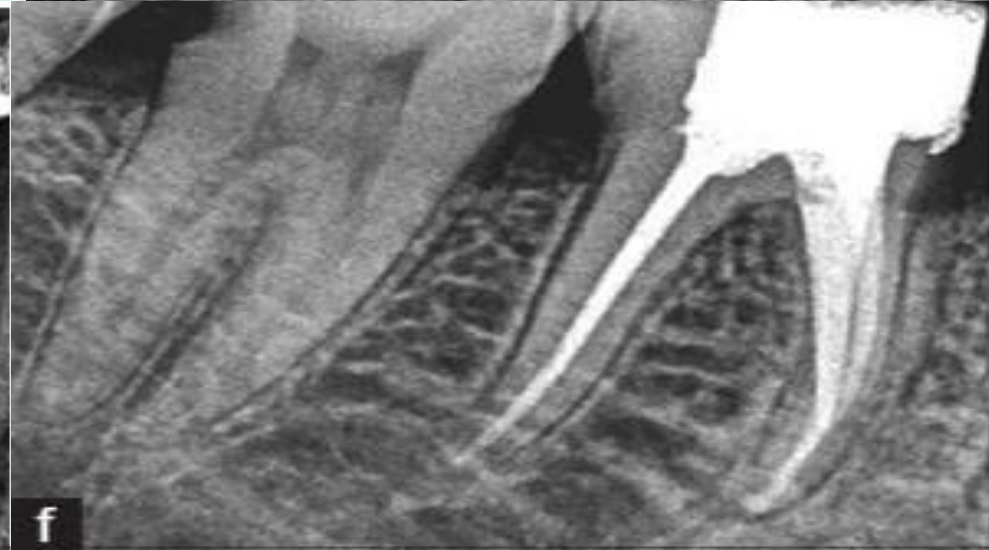

CASE 11

▶ INSTRUMENT RETRIEVAL WRT 34

▶ OPERATOR : DR KRITIKA

▶ OBSERVER : DR BHARATH

DR AABAHANSH

DR MANDEEP

DR KARTIKA



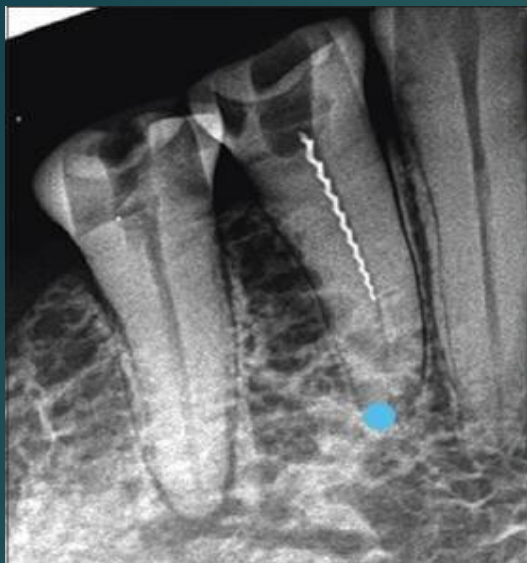

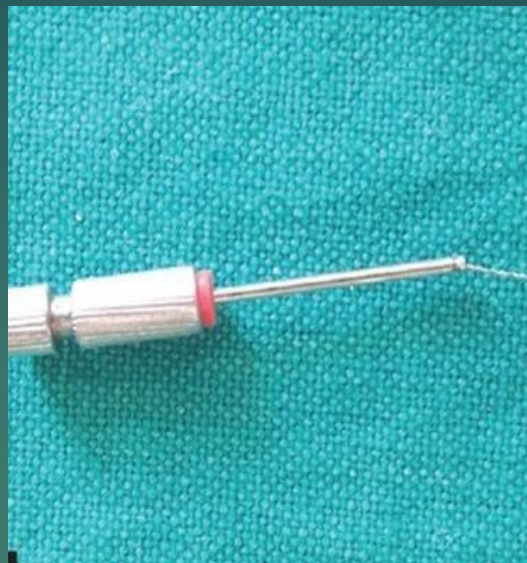

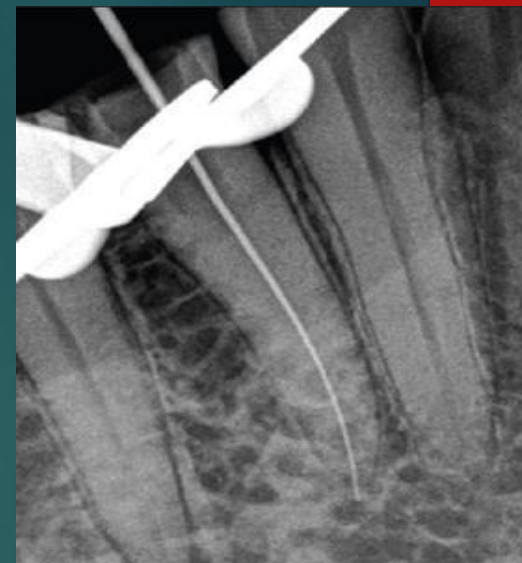

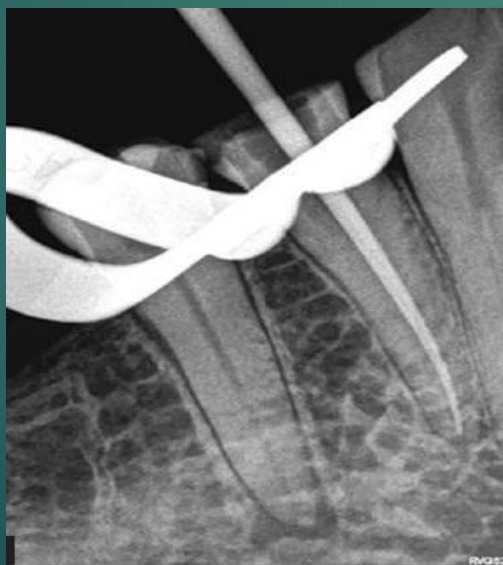

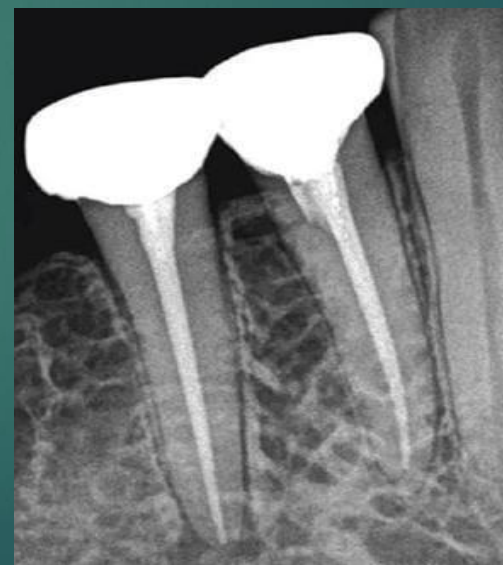

CASE 12

- ▶ APEXIFICATION WRT 21
- ▶ OPERATOR : DR PRATIK
- ▶ OBSERVER : DR BHARATH
DR AABAHANSH
DR MANDEEP
DR KARTIKA

